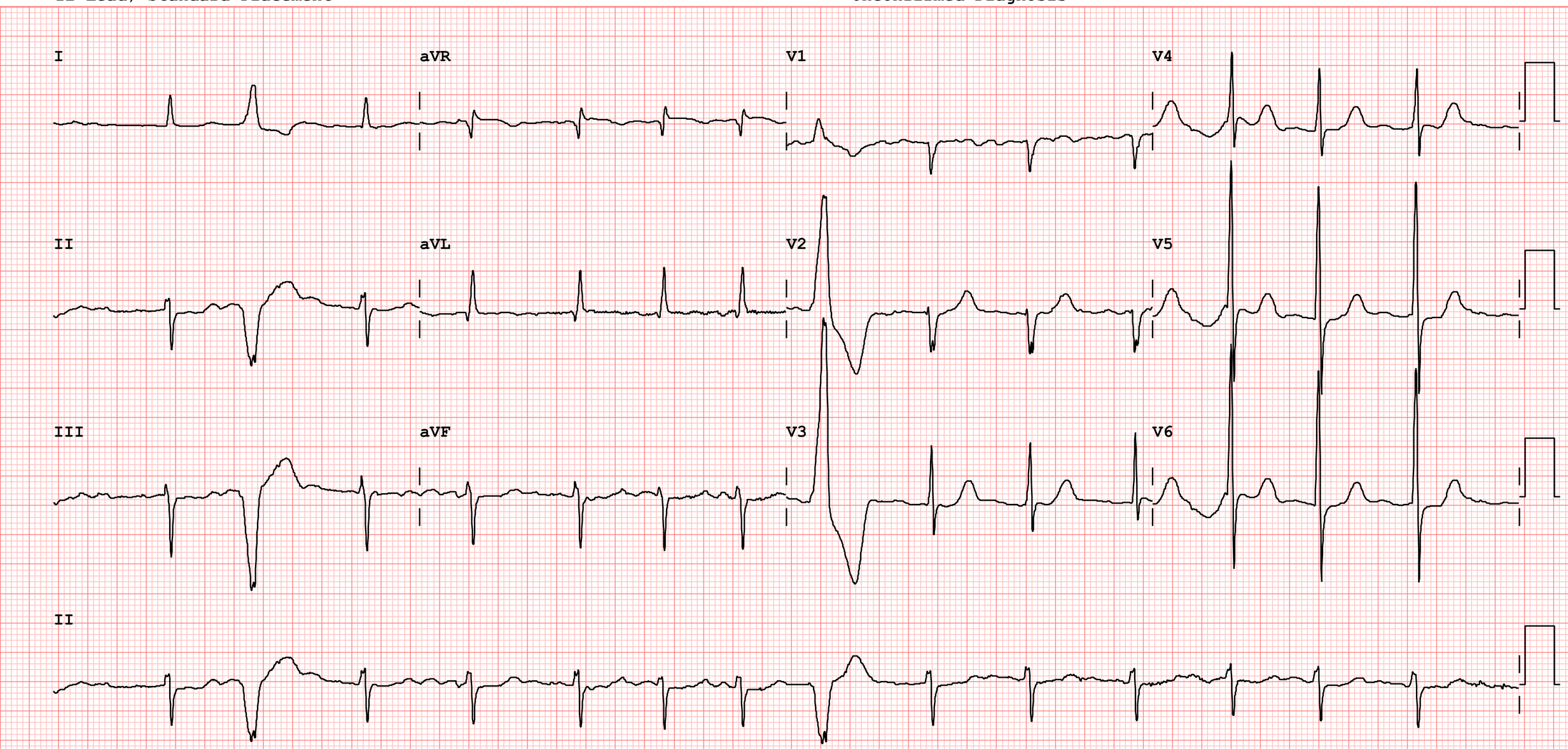
GANDU LAXMAIAH 26/10/2021 18:17:10

75 Years Male SRINIVASA HEART CENTRE,HNK,WGL.

Rate	93	. ATRIAL FIBRILLATION	? atrial activity
RR	645	. MULTIPLE VENTRICULAR PREMATURE COMPLEXES	V complexes w/ short R-R intervls
PR		. LEFT ANTERIOR FASCICULAR BLOCK	axis(240,-40), init forces inf
QRSD	96	. MINIMAL ST DEPRESSION, LATERAL LEADS	ST <-0.04mV, I aVL V5 V6
QT	385	. BORDERLINE PROLONGED QT INTERVAL	QTc >475mS
QTcB	479	. BASELINE WANDER IN LEAD(S) V1	
QTcF	446		
--AXIS--			
P			
QRS	-51		
T	50		

- ABNORMAL ECG -

12 Lead; Standard Placement Unconfirmed Diagnosis



Device: Speed: 25 mm/sec Limb: 10 mm/mV Chest: 10.0 mm/mV F 60~ 0.15-150 Hz 100B CL P?